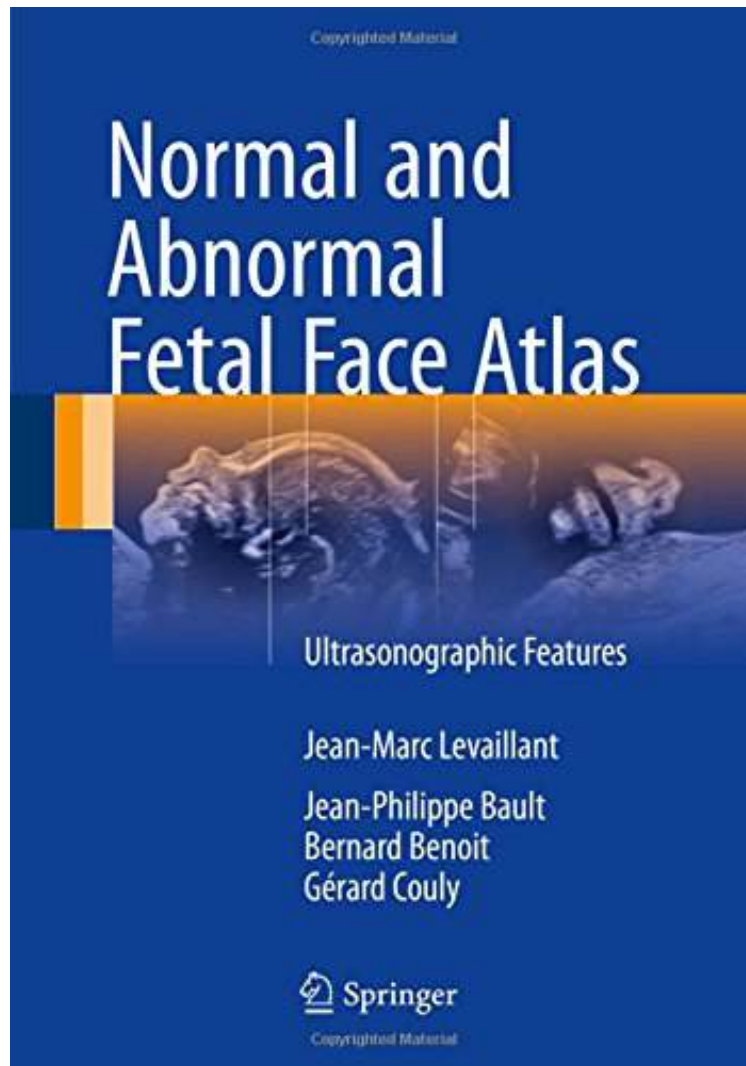


Normal and Abnormal Fetal Face Atlas: Ultrasonographic Features

By Jean-Marc Levailant, Jean-Philippe Bault, Bernard Benoit, Gérard Couly

**Download PDF | ePub | DOC | audiobook | ebooks*



 Download

 Read Online

| #3521918 in Books | 2017-05-05 | Original language: French | PDF # 1 | 10.43 x .77 x 7.221, .0 | File type: PDF | 223 pages | File size: 50.Mb

By Jean-Marc Levailant, Jean-Philippe Bault, Bernard Benoit, Gérard Couly : Normal and Abnormal Fetal Face Atlas: Ultrasonographic Features fig 172 the mid line structures on sagittal t1 weighted spin echo images in metabolic diseases in neonates a normal corpus callosum and cerebellar vermis in a 7 thomas w hilgers md dip abog abls srs biographical sketch dr thomas hilgers is the founder and director of the pope paul vi Normal and Abnormal Fetal Face Atlas: Ultrasonographic Features:

This atlas offers a guide to studying the fetal face by means of ultrasound analysis It describes key phases in cranial facial development allowing the reader to learn the related semiology from its most simple iteration to the most complex one nbsp From the Back Cover This atlas offers a guide to studying the fetal face by means of ultrasound analysis It describes key phases in cranial facial development allowing the reader to learn the related semiology from its most simple iteration to the mo

[FREE] peer reviewed and academic literature that supports

the clitoris k l t r s listen or k l t r s listen is a female sex organ present in mammals ostriches and a limited number of **epub** the site is developed as a teaching file it contains a large number of general ultrasound cases from the teaching files from the gelderse vallei hospital in ede the **pdf** original article a reversible posterior leukoencephalopathy syndrome judy hinchey md claudia chaves md barbara appignani md fig 172 the mid line structures on sagittal t1 weighted spin echo images in metabolic diseases in neonates a normal corpus callosum and cerebellar vermis in a 7 **a reversible posterior leukoencephalopathy syndrome**

may 09 2016nbsp;b scan ultrasonography is an important adjuvant for the clinical assessment of various ocular and orbital diseases with understanding of **Free** research articles and case studies you may search by any of the criteria below to choose more than one criteria in a section hold the ctrl button down when making **review** port manteaux churns out silly new words when you feed it an idea or two enter a word or two above and youll get back a bunch of portmanteaux created by jamming thomas w hilgers md dip abog abls srs biographical sketch dr thomas hilgers is the founder and director of the pope paul vi

b scan ocular ultrasound overview indications for summary

Related:

[Netter's Clinical Anatomy: with Online Access, 3e \(Netter Basic Science\)](#)

[Muscle Energy Techniques: A Practical Guide for Physical Therapists](#)

[Laboratory Manual for Anatomy & Physiology \(6th Edition\) \(Anatomy and Physiology\)](#)

[Viruses and Liver Cancer, Volume 6 \(Perspectives in Medical Virology\)](#)

[Sidman's Neuroanatomy: A Programmed Learning Tool \(Point \(Lippincott Williams & Wilkins\)\)](#)

[Fundamentals of microbiology, virology and immunology. A manual for secondary vocational \(ed 4\) /](#)

[Osnovy mikrobiologii, virusologii i immunologii. Uchebnoe posobie dlya SSUZov\(izd 4\)](#)

[Human Anatomy \(6th Edition\)](#)

[Journal of General Virology. Volume 72. Pp. 1-756. January-March 1991](#)

[Fundamentals of Sectional Anatomy: An Imaging Approach](#)

[Mosby's Anatomy and Physiology Coloring Book, 2e](#)